

# Interleukin (IL) 17 expression in Iraqi bladder carcinoma Patients

Hind M. Mousa

Pathological analysis department, faculty of science, University of Thi-Qar

Received: 13 August 2017 / Accepted: 10 October 2017

**Abstract**: Interleukin (IL- 17) is pro inflammatory cytokines produced by CD4+ T-helper17 (Th17)cell .It has a vital effect on cells of the immune system playing crucial roles in pathogenesis of immune-mediated diseases, like-cancers. The current study was designed to detect the protein expression of IL-17 in Iraqi bladder carcinoma patients, and its correlation with clinical grades. Tissue samples were collected from 45 patients with bladder carcinoma. The immunoexpression of IL-17 was detected by using IL-17 monoclonal antibody. The results of Immunohistochemical (IHC) studying showed that tissues with positive (IL-17) expression were low in bladder cancer patients practically in low grades with significant difference, it is concluded that IL-17 expression can be used as indicators for procession in bladder cancer.

Key word: IL-17, Bladder Cancer, IHC, Carcinoma.

**Corresponding author**: should be addressed (Email: hindmousa155@yahoo.com)

#### **Introduction:**

IL-17 is a pro inflammatory intercessor on numerous cell types (1). There are various studies in IL-17 in raising inflammatory responses, information on the role of this interleukin in tumor evolvement are conflicting (2).

IL-17-secreting Th17 promotes inflammation and thus may promote tumor growth and tumor regression. IL-17 appears to have role inflammationprotumor in associated cancer that relies on its proangiogenic property of surrounding endothelial cells and fibroblasts (3) Radosavljevic et al. disclosed IL-17 can work as a prognostic biomarker for colorectal cancer growth(4) Wang et al. indicated it has a role in proliferation of cervical cancer cells by IL-6 (5). On the other hand, antitumor functions of IL-17 have also been famed. For example, IL-17 has been shown to induce IL-6 and IL-12 to stimulate tumor-specific cytotoxic lymphocyte development (6). Moreover, Muranski et al. showed that the release of IL-17 by Th17-polarized cells constituted tumors more effective than by Th1 cells (7). Other study has revealed that IL-17 CD8<sup>+</sup> cytotoxic provoke lymphocyte responses by IL-2 and human leukocyte antigen I (HLA-I) against melanoma (8). IL-17 behaves as port between the inflammatory and cellular mediated response immunity in cancer. IL-17 hastened expression of chemokines and matrix metalloproteinases enzymes fibroblasts and lung epithelial cells, like to the actions of inflammatory cytokines TNF and IL-1 (9). Those data are uniform with many findings encouraging the idea of proinflammatory role for IL-17 in vitro (10) .For the above data we aimed to evaluate protein expression of the IL-17 in Iraqi patient with bladder carcinoma and to describe the relation between its expression and clinical grades.

### **Material & Method**

Forty five biopsies tissues samples from patients with bladder carcinoma (BC) were included in this study, the patient samples were collected from AL-Yarmook Teaching Hospital. The diagnosis of these tissue blocks were based on the obtained histopathological records of bladder biopsy samples by pathologist in hospital laboratory. The tissue sections were put on positive slides charged and stained immunohistochemically for IL-17. Immunohistochemical staining was using the Novocastra Polymer Detection Systems (Envision technique) by using commercial kit Novocastra. Newcastle. RE7150-K, the slides were de-waxed in xylene, rehydrated in graded alcohols then antigen retrieval carried out using microwave for ten minutes . All of the

slides were treated with anti IL-17 monoclonal antibody, dilution 1:50 for overnight, then incubated with a post primary block solution for 30 minutes. In the next step the slides were rinsed gently in PBS  $2 \times 5$  and tissue sections incubated with a secondary antibody Novolink TM polymer mouse immunoglobulins) for rabbit minutes, washed in PBS 2× 5 . After washing, the samples were stained with diluted liquid DAB, and then counter hematoxylin. stained with washed, dehydrated then mounting, and examining under light microscope at 10X,20X,40X magnification.

## **Results & Discussion**

Most our study patients had transitional cell carcinoma as the type of bladder tumors Concerning the grading of the tumors , our study showed that most of patients presented with low grade  $G \leq 1$  tumor (53.3 %),while 46.7% were with high grade  $G \geq 2$  tumor (Figure 1) .

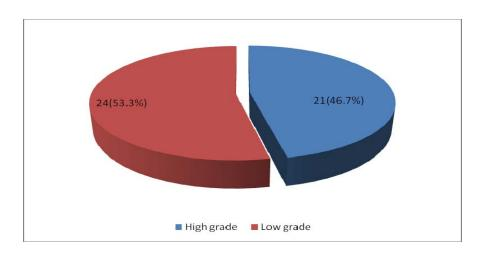

Figure (1): Pie chart showing the distribution of BC cases according to clinical grades

IL-17 multifunctional is a cytokine. It has dual effect on tumor development and antitumor immunity. In this study the patients with positive protein expression of IL-17 was low in comparison with those patients with negative expression (20 (44%),25(56%), respectively) (Table 1). The majority of high grade tumor cases showed positive immunohistochemical IL-17 expression 13(65 %), while only 7 cases (35%) of low grade tumors showed positive immunohistochemical IL-17 expression, significant difference was noted (Table 1). Most of the patients that identified by positive anti-IL-17 reaction demonstrated moderate positive reaction (Figure 2). These results agreed with Baharlou et al. results in bladder cancer and breast cancer who found that patients are in low grade and early stage of cancer significantly low levels of IL-17 (11,12). These results possibly point sustainable chemotherapy radiotherapy effects on oppress IL-17procucing Th17 cells in early grades. Also, lower inflammation-induced IL-17 can be companion with absence of angiogenesis, while in tumor advancement, increased IL-17producing Th17 is foressable (11). Thus, raised IL-17 in advance stage of cancer, and angiogenic factors agreed with the fact that IL-17 was evinced to metastasis induce through expression of VEGF enhancing both angiogenesis and lymphangiogenesis, Afterwards, leading to metastasis of many tumors (13).

So, IL-17 cytokine can be used as an indicator for advancement and immune response to bladder cancer.

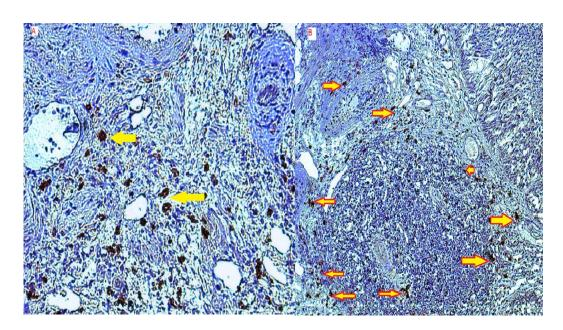

Figure(2): A: Immunohistochemical tissue expression of IL-17 in Bladder Cancer tissues showing moderate positive IL-17 immunostaining (Brown-arrow-20X). B: Positive IL-17 immunostaining (Brown-arrow-10X)

parameter		IL-17 EXPRESSION		Total	P-value
		positive	negative	Total	χ2 –value
Grade of UBC	Low grade (G≤1)	7(35%)	17(68%)	24(53.3%)	0.0274 4.861 * *p≤0.5 significant
	High grade (G≥2)	13(65%)	8 (32%)	21(46.7%)	
Total		20	25	45	

Table (1): The percentage of IL-17 expression in bladder carcinoma patients in relation to the tumor grade.

### References

- Moseley, T.A.; Haudenschild, D.R.; Rose L, and Reddi, A.H. (2003). Interleukin-17 family and IL-17 receptors. *Cytokine Growth Factor Rev.* 14:155–174.
- 2- Murugaiyan, G. and Saha, B. (2009). Protumor vs antitumor functions of IL-17. *J. Immunol.*, *183*:4169–4175.
- 3- Zhang, B.; Rong, G.; Wei, H.; Zhang, M.; Bi, J.; Ma, L.; Xue, X.; Wei, G.; Liu, X. and Fang, G. (2008). The prevalence of Th17 cells in patients with gastric cancer. *Biochem. Biophys. Res. Commun.*, 374:533–537.
- 4- Radosavljevic, G.; Ljujic, B, Jovanovic, I.; Srzentic, Z.; Pavlovic, S.; Zdravkovic, N.; Milovanovic, M.; Bankovic, D.; Knezevic, M.; Acimovic, L.J. and Arsenijevic, N. (2010). Interleukin-17 may be a valuable serum tumor marker in patients with colorectalcarcinoma. *Neoplasma.*, 57:135– 144
- 5- Wang, L.; Yi, T.; Kortylewski, M.; Pardoll, D.M.; Zeng, D. and Yu, H. (2009). IL-17 can promote tumor growth through an IL-6-Stat3 signaling pathway. *J. Exp. Med.* 206:1457–1464.
- 6- Jovanovic, D.V.; Di Battista, J.A.; Martel-Pelletier, J.; Jolicoeur, F.C.; He, Y.; Zhang, M.; Mineau, F. and Pelletier, J.P. (1998). IL-17 stimulates the production and expression of proinflammatory cytokines, IL-beta and TNF-alpha, by human macrophages. *J Immunol*. 160:3513–3521.
- 7- Muranski, P.; Boni, A.; Antony, P.A.; Cassard, L.; Irvine, K.R.; Kaiser, A.; Paulos, C.M.; Palmer, D.C.; Touloukian, C.E.; Ptak, K.; Gattinoni, L.; Wrzesinski, C.; Hinrichs, C.S.; Kerstann, K.W.; Feigenbaum, L.; Chan, C.C. and Restifo, N.P. (2008). Tumor-specific Th17-

- polarized cells eradicate large established melanoma. *Blood.*, 112:362–373.
- 8- Munegowda, A.; Deng, Y.; Mulligan, S.J. and Xiang, J. (2011). Th17 and Th17-stimulated CD8+ T cells play a distinct role in Th17-induced preventive and therapeutic antitumor immunity. *Cancer Immunol. Immunother*. 60:1473–1484.
- 9- Kolls, J.K. and Linden A. (2004) Interleukin-17 family members and inflammation. *Immunity*. 21:467–476.
- 10- Chang, S.H.; Mirabolfathinejad, S.G.; Katta, H.; Cumpian, A.M.; Gong, L.; Caetano, M.S.; Moghaddam, S.J. and Dong, C. (2014). T helper 17 cells play a critical pathogenic role in lung cancer. *Proc. Natl. Acad. Sci. U S A.* 111 (15): 5664-5669.
- 11- Baharlou, R.; Vasmehjani, A.; Dehghani, A.; Ghobadifar, M.A. and Khoubyari, M. (2014). Reduced interleukin-17 and transforming growth factor Beta levels in peripheral blood as indicators for following the course of bladder cancer. *Immune Netw.* 14(3):156-163.
- 12- Baharlou, R.; Atashzar, M.R.; Vasmehjani, A.A.; Rahimi, E.; Khoshmirsafa, M.; Seif, F. and Mahdiyar, M. (2016). Reduced levels of T-helper 17-associated cytokines in the serum of patients with breast cancer: indicators for following the course of disease. *Cent. Eur. J. Immunol.*, 41(1):78-85.
- 13- Yang, B.; Kang, H.; Fung, A.; Zhao, H.; Wang, T. and Ma, D. (2014). The role of interleukin 17 in tumour proliferation, angiogenesis, and metastasis. *Mediators Inflamm*. 2014: 623759.